Label-free vascular imaging & anatomical referencing

Liver and kidneys

LIVER
(Cranial-Caudal)



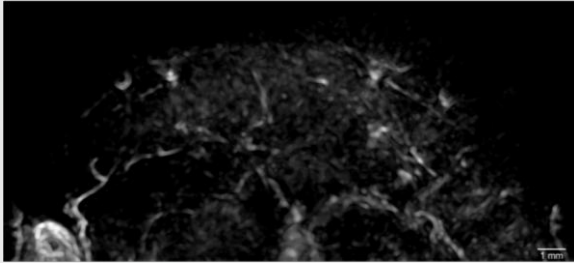

(Ventral-Dorsal)



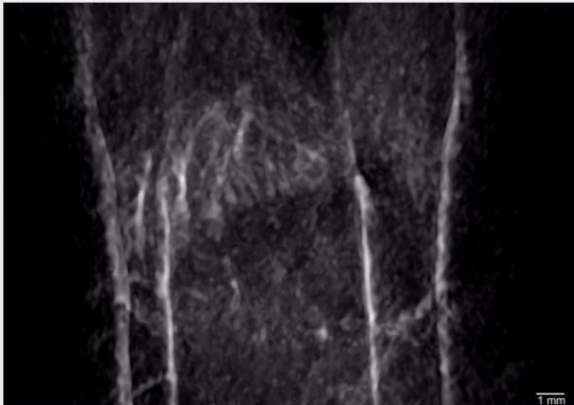

KIDNEY
(Cranial-Caudal)



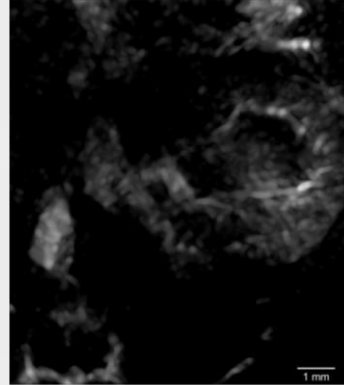

(Ventral-Dorsal)



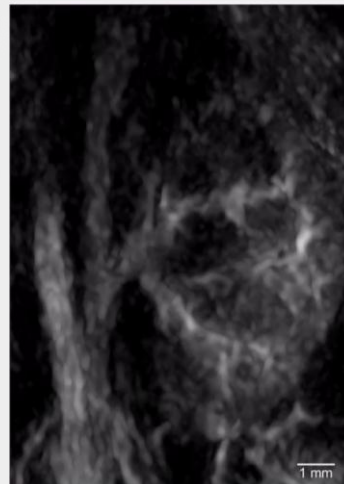

Fly-through videos showing 5-mm thick coronal and transverse sections of the liver and right kidney
Click on a picture to play the video

Sub-millimeter spatial 3D resolution:

0.15 mm x 0.15 mm in transverse planes

0.15 mm x 0.42 mm in sagittal and coronal planes

